

REVIEW Open Access

Hamartomatous polyposis syndromes: A review

Anne Marie Jelsig^{1*}, Niels Qvist², Klaus Brusgaard³, Claus Buhl Nielsen⁴, Tine Plato Hansen⁵ and Lilian Bomme Ousager³

Abstract

Hamartomatous Polyposis Syndromes (HPS) are genetic syndromes, which include Peutz-Jeghers syndrome, Juvenile polyposis syndrome, PTEN hamartoma tumour syndrome (Cowden Syndrom, Bannayan-Riley-Ruvalcaba and Proteus Syndrome) as well as hereditary mixed polyposis syndrome. Other syndromes such as Gorlin Syndrome and multiple endocrine neoplasia syndrome 2B are sometimes referred to as HPS. HPS is characterized by the development of hamartomatous polyps in the gastrointestinal tract as well as several extra-intestinal findings such as dermatological and dysmorphic features or extra-intestinal cancer. The syndromes are rare and inherited in an autosomal dominant manner.

The diagnosis of HPS has traditionally been based on clinical criteria, but can sometimes be difficult as the severity of symptoms range considerably from only a few symptoms to very severe cases - even within the same family. *De novo* cases are also frequent. However, because of the discovery of several associated germline-mutations as well as the rapid development in genetics it is now possible to use genetic testing more often in the diagnostic process. Management of the syndromes is different for each syndrome as extra-intestinal symptoms and types of cancers differs

Clinical awareness and early diagnosis of HPS is important, as affected patients and at-risk family members should be offered genetic counselling and surveillance. Surveillance in children with HPS might prevent or detect intestinal or extra-intestinal complications, whereas in adulthood surveillance is recommended due to an increased risk of cancer e.g. intestinal cancer or breast cancer.

Keywords: Hamartomatous polyposis syndromes, PTEN hamartoma tumor syndrome, Peutz-Jeghers syndrome, Juvenile polyposis syndrome, neurofibromatosis type 1, Gorlin Syndrome, Juvenile polyp, Polyposis

Introduction

Hamartomatous Polyposis Syndromes (HPS) are rare genetic syndromes characterized by the development of hamartomatous polyps in the gastrointestinal tract (GI-tract). Despite variable phenotypic expression of the syndromes affected patients have an increased risk of cancer and surveillance is relevant from an early age. The aim of this article is to give an updated review of clinical features, genetics, treatment and surveillance of HPS.

Methods

This review is based on a literature search using PubMed and Medline including original articles, reviews, cases and clinical guidelines. The search terms were "hamartomatous polyposis syndromes", "Peutz-Jeghers syndrome", "juvenile polyposis syndrome", "Peutz-Jeghers polyp", "juvenile polyp", "PTEN hamartoma tumour syndrome" (Cowden syndrome, Bananyan-Riley-Ruvalcaba), "hereditary mixed polyposis syndrome", "Neurofibromatosis type 1", "Gorlin Syndrome" and "multiple endocrine neoplasia syndrome 2B". Inclusionand exclusion criteria: Case reports, retrospective cohort studies and papers discussing guidelines for therapy, surveillance, phenotype or genetics were included. Reviews were mostly used to search the bibliography to identity additional papers of interest. When newer papers were based on or discussing older papers e.g. surveillance strategy the newest paper was included. Each paper, which was identified in the search, was reviewed in order to determine suitability. Only English language articles up to January 2014 were included.

Full list of author information is available at the end of the article



^{*} Correspondence: anne.marie.jelsig@rsyd.dk

¹Department of Clinical Genetics, Odense University Hospital and Institute of Clinical Research, University of Southern Denmark, Sdr. Boulevard 29, 5000 Odense C, Denmark

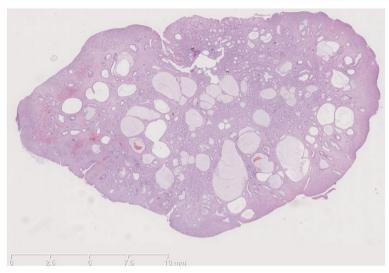

Figure 1 Histopathology of a juvenile polyp with characteristic cystic glands.

Background

Hamartomatous polyps in the GI-tract are rare compared to neoplastic and hyperplastic polyps. However, the hamartomatous polyp is the most common type of polyps in children [1]. The prevalence in the entire population is unknown but some suggest a prevalence of approximately 2% in the paediatric population [2].

Hamartomatous polyps are most often diagnosed by endoscopy and symptoms include rectal bleeding, pain, anaemia, prolapsing polyp, diarrhoea and/or melena [3]. The hamartomatous polyps vary in size and may have a characteristic histological structure, which makes it possible to distinguish between the *Peutz-Jeghers polyp* and

the *juvenile polyp*. Peutz-Jeghers polyps are typically multilobulated with a papillary surface and branching bands of smooth muscle covered by hyperplastic glandular mucosa [4]. The term "*juvenile polyps*" refer to a special histopathology and not the age of onset as the polyp might be diagnosed at all ages. The juvenile polyp has a spherical appearance and is microscopically characterized by overgrowth of an oedematous lamina propria with inflammatory cells and cystic glands (Figures 1 and 2). It might be difficult the distinguish between an inflammatory and a juvenile polyp [2].

Solitary hamartomatous polyps in the gastrointestinal tract is generally not considered to be associated with an

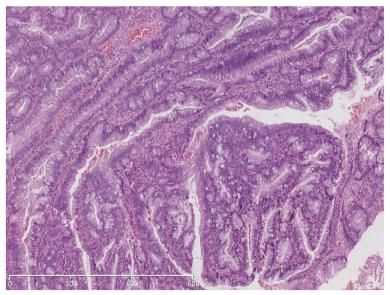

Figure 2 Histopathology of a juvenile polyp with dysplasia.

increased risk of cancer [5], but >2 polyps and/or a family history of colorectal cancer or polyps should lead to suspicion of HPS. In addition to the occurrence of polyps, many of syndromes also manifest with extra-intestinal findings such as developmental delay, dermatological abnormalities or extra-intestinal cancer. HPS should be distinguished from *Adenomatous Polyposis Syndromes* such as Familiar Adenomatous Polyposis Syndrome (FAP) or MUTYH-associated Polyposis (MAP), which are dominated by the presence of adenomas.

The syndromes are inherited in an autosomal dominant pattern with offspring having a 50% risk of inheriting the condition. The expressivity of the phenotype is variable and penetrance is often 100%. During the past two decades several genes have been associated with HPS (Table 1). Detection of a germline mutation in the proband makes identification and surveillance of at-risk family members possible. Thus genetic counselling should be a cornerstone in the diagnostic approach to patients suspected for a polyposis syndrome. Furthermore affected patients and at-risk family members should be offered surveillance. The lack of long-term follow-up studies of the effect of surveillance, presumable ascertainment bias in the reported risks of cancer and the somewhat unknown pathogenic basis for cancer-development makes decision on a surveillance program challenging.

HPS include several syndromes of which the following are discussed in this article: *Juvenile polyposis syndrome, PTEN-hamartoma tumor syndrome, Peutz-Jeghers syndrome, and Hereditary mixed polyposis syndrome.*

Juvenile polyposis syndrome

Juvenile polyposis syndrome (JPS) is characterized by the occurrence of multiple juvenile polyps in the GI-tract. The incidence is approximately between 1:100.000 to1:160 000 [3]. The number of polyps varies from 1 to over a 100, and may be found in the entire GI-tract but mostly in the colon, rectum and ventricle. The age at diagnosis varies considerably, but symptoms usually present themselves in the first and second decade [9].

The diagnostic criteria for JPS was established in 1975 and later revised by *Jass et al.* [10]. According to these one of the following must be present:

- 1) More than five juvenile polyps in the colorectum or/
- 2) Multiple juvenile polyps throughout the GI-tract or/ and
- 3) Any number of juvenile polyps with a family history of juvenile polyposis

JPS is inherited in an autosomal dominant manner and 20-50% of affected patients have a positive family history [9]. In patients fulfilling the diagnostic criteria it is possible to detect mutations in *BMPR1A* in 20-30% of patients, and in *SMAD4* in 20-30% of the patients. Both genes are part of the transforming growth factor (TGF-beta) pathway.

An increased lifetime risk for both colorectal cancer (CRC) and gastric cancer has been documented in several studies: *Howe et al.* reported a 38% lifetime risk of developing CRC and 21% for upper GI cancer [11]. *Brosens et al.* reported a relative risk of developing CRC of 34.0 with the cumulative lifetime risk of 38.7% [12]. Median age at diagnosis was in the latter study 42 years. Pancreatic cancer, and cancer of the small intestine has been reported in a small number of patients with JPS [11,13]. Reports suggest that *SMAD4*-mutations carriers have a significant higher frequency of gastric polyps and gastric cancer than *BMPR1A*-mutation carriers [14,15].

There is no international consensus on treatment or prophylactic surgery for patients. For some patients endoscopic polypectomies will be sufficient. Prophylactic total – or subtotal colectomy or gastrectomy should be considered in patients with multiple polyps, severe symptoms or a family history of CRC [16-18]. Proctocolectomy and subtotal colectomy with ileorectal anastomosis need endoscopic follow-up because of high recurrence-rate of polyps [16].

For asymptomatic at-risk members of JPS-families (e.g. mutation-positive individuals) British recommendations

Table 1 Overview of the most common Hamartomatous Polyposis Syndromes

	Genes	Hallmark features	Cancer by site	Approx. mutation detection rate (%)
Juvenile polyposis syndrome	SMAD4, BMPR1A	Multiple Gl-polyps, epistaxis,* telangiectasia*	Colon, rectum and stomach	60% [2]
PTEN-hamartoma syndrome: Cowden Syndrome	PTEN	Lhermitte-Duclos disease, trichilemmoma, skin hamartoma, macrocephaly,	Breast, thyroid, uterus, colon	Up to 80% [6]
PTEN-hamartoma syndrome: Bannayan-Riley-Ruvalcaba	PTEN	Macrocephaly, lipomatosis, pigmented macules of the glans penis	As above	60% [7]
Peutz-Jeghers syndrome	STK11 (LKB1)	Mucocutanous melanosis and polyposis of the Gl-tract	Colon, stomach, breast, pancreas (cervix, ovarian)	80%-94% [8]
Hereditary mixed polyposis syndrome	(BMPR1A, GREM1)	Atypical polyposis with juvenile polyps, adenomas, hyperplastic and inflammatory	Colon and rectum	Unknown

^{*}In SMAD4 mutation carriers.

from 2009–10 suggest surveillance with colonoscopy every 1–2 years from age 15–18 years until age 70 and gastro-duodenoscopy from age 25 with a 1–2 year interval [18]. Howe et al. suggested that mutation carriers and asymptomatic patients should have colonoscopy every three years from age 15 years, while patients who have polyps should be examined every year [17]. They also suggested gastroduodenoscopy to be performed from age 15. Latchford et al. concluded that that small-bowel disease is not a significant clinical problem in JPS and as such surveillance of the small intestines should not be performed in all patients [3].

Patients with SMAD4 mutations should be screened for hereditary hemorrhagic telangiectasia, (HHT) symptoms, in particular the presence of pulmonary AV-malformations. McDonald et al. published guidelines for managing HHT patients [19]. A recent report described the presence of thoracic aortic dilatation in a SMAD4-mutation carrier and the authors suggested that the thoracic aorta should be screened in these patients [20].

BMPR1A is located in the same chromosomal region as *PTEN* and larger deletions involving both genes have been reported [21]. These patients present with a severe form of JPS with onset in early childhood (sometimes called Juvenile polyposis of infancy) or might have symptoms of both Cowden syndrome and JPS.

PTEN-hamartoma Tumour syndrome

PTEN-hamartoma Tumour syndrome include the clinical entities of Cowden syndrome (CS), Bannayan-Riley-Ruvalcaba (BRRS), *PTEN*-related Proteus syndrome (PS), and Proteus-like syndrome.

Cowden syndrome

CS is characterized by overgrowth of multiple hamartomas involving several organs. The incidence is thought to be approximately 1:200 000, but the expressivity of the syndrome varies greatly [6]. Because Cowden syndrome (CS) is likely underdiagnosed, the actual proportion of *de novo* cases cannot be determined. CS is inherited in an autosomal dominant manner and mutations may be found in *PTEN*. The mutations are typically pointmutations or smaller deletions or insertions. The mutation-detection rate in patients fulfilling the diagnostic criteria has been reported to 80% [6] in earlier reports, however the mutation-detection rate might be lower as suggested by *Pilarksi et al.* [22].

The clinical features of CS involve benign mucocutaneous lesions and Lhermitte-Duclos Disease (LDD). LDD is dysplatic cerebellar gangliocytoma and mucocutaneous lesions include trichilemmomas, acral keratoses and papillomatous lesions. Macrocephaly is a hallmark feature and has been reported in 84% of CS patients with *PTEN*-

mutations [23]. In the third decade of life more than 90% of CS-patients have symptoms. International diagnostic clinical criteria were established in 2000 [24] and have been revised over the years. In a recent article *Pilarski et al.* found that e.g. benign breast disease or genitourinary malformations could not be used as diagnostic criteria, whereas e.g. autism spectrum disorders, colon cancer and esophageal glycogenic acanthosis could be included [22]. The clinical criteria of the PTEN-hamartoma tumor syndrome as suggested by *Pilarski et al.* can be seen in Table 2.

The increased risk of cancer in CS-patients is well described and involves especially the thyroid (non-medullary) and breast. Bubien et al. [25] calculated standardised incidence ratios (SIR) for several cancer-sites in a cohort of PTEN-mutation positive patients. The authors found SIR for breast cancer to be 39.1, thyroid cancer 43.2 (female) and 199.5 (male), melanoma 28.3 (female) and 39.4 (male) and endometrial cancer 48.7. The cumulative risk of cancer was at the age of 70 years estimated to 85% for any cancer, 77% for breast-cancer in females and 38% for thyroid cancer (20). Tan et al. [26] reported a life-time risk of breast cancer to be 85.2%, thyroid cancer 35.2%, endometrial cancer 28.2%, colorectal cancer 9.0%, renal carcinoma 33.6% and melanoma 6%. The study included 368 PTEN-mutations positive individuals (295 index patients and 73 relatives identified following screening) and thus the high risk-estimates might be an ascertainment bias.

Hamartomatous polyps are the most common abnormal finding in the GI-tract in CS-patients [27] and have been reported in 35-85% of patients [28]. Ganglioneuromatous polyps, colonic lipomas and other types of polyps such as hyperplastic polyps, adenomas or inflammatory polyps might also be present. *Heald et al.* found that 50.4% (n = 62) of 127 patients with *PTEN*-mutations had GI-polyps and 24 patients had both upper and lower GI-polyps [28]. *Stanich et al.* [29] reported that 9 out of 10 patients meeting the diagnostic criteria had GI-polyps, with 7 patients having more than one polyp.

Surveillance of the breast, thyroid and endometrial cancer is indicated and the increased risk of colorectal cancer, renal cell carcinoma and possibly melanoma should be taken into consideration. *Tan et al.* suggests that *PTEN*-mutation carriers under the age of 18 years should undergo annual targeted history and physical examination (including dermatologic examination, neurological and psychological testing) as well as baseline thyroid examination with ultrasound [26]. From age 30 women should have an annual mammogram and an annual endometrial sampling or transvaginal ultrasound. From age 40 both men and woman should have biannual colonoscopy and biannual renal ultrasound. For patients with a heavy polyp burden more frequent colonoscopy should be considered [26]. Guidelines from the National Comprehensive Cancer

Table 2 Clinical criteria for *PTEN* hamartoma tumor syndrome as suggested by *Pilarski et al.* [22]

Major criteria

- Breast cancer
- · Endometrial cancer (epithelial)
- · Thyroid cancer (follicular)
- Gastrointestinal hamartomas (including ganglioneuromas, but excluding hyperplastic polyps; ≥3)
- · Lhermitte-Duclos disease (adult)
- Macrocephaly (≥97 percentile: 58 cm for females, 60 cm for males)
- · Macular pigmentation of the glans penis
- Multiple mucocutaneous lesions (any of the following)
 - o Multiple trichilemmomas (≥3, at least one biopsy proven)
 - o Acral keratoses (≥3 palmoplantar keratotic pits and/or acral hyperkeratotic papules)
 - o Mucocutaneous neuromas (≥3)
 - o Oral papillomas (particularly on tongue and gingiva), multiple (≥3) OR biopsy proven OR dermatologist diagnosed

Minor criteria

- Autism spectrum disorder
- Colon cancer
- · Esophageal glycogenic acanthosis (≥3)
- Lipomas (≥3)
- Mental retardation (ie, IQ ≤ 75)
- · Renal cell carcinoma
- · Testicular lipomatosis
- Thyroid cancer (papillary or follicular variant of papillary)
- Thyroid structural lesions (eg, adenoma, multinodular goiter)
- Vascular anomalies (including multiple intracranial developmental venous anomalies)

Operational diagnosis in an individual (either of the following)

- Three or more major criteria, but one must include macrocephaly, Lhermitte-Duclos disease, or gastrointestinal hamartomas; or
- 2. Two major and three minor criteria.

Operational diagnosis in a family where one individual meets revised *PTEN* hamartoma tumor syndrome clinical diagnostic criteria or has a *PTEN* mutation:

- 1. Any two major criteria with or without minor criteria; or
- 2. One major and two minor criteria; or
- 3. Three minor criteria.

Network (NCCN) are listed in Table 3. NCCN also emphasizes addressing the risk for relatives, genetic counseling and discussion of reproductive options [30].

Bannayan-Riley-Ruvalcaba

Bannayan-Riley-Ruvalcaba syndrome is a part of the clinical spectrum caused by *PTEN*-mutations. *Marsch et al.* found that 60% of 43 patients with clinical BRRS had germline mutations in *PTEN* [7].

Table 3 Management program for men and woman with CS from the National Comprehensive Cancer Network [30]

Woman

- Breast awareness starting at age 18 y
- Clinical breast exam, every 6–12 month, starting at age 25 y or 5–10 y before the earliest known breast cancer in the family
- Annual mammography and breast MRI screening starting at age 30–35 y or individualized based on earliest age of onset in family
- For endometrial cancer screening, encourage patient education and prompt response to symptoms and participation in a clinical trial to determine the effectiveness or necessity of screening modalities
- Discuss risk-reducing mastectomy and hysterectomy and counsel regarding degree of protection, extent of cancer risk and reconstruction options
- Address psychosocial, social, and quality-of-life aspects of undergoing risk-reducing mastectomy and/or hysterectomy

Men and Woman

- Annual comprehensive physical exam starting at age 18 y or 5 y before the youngest age of diagnosis of a component cancer in the family (whichever comes first), with particular attention to breast and thyroid exam
- Annual thyroid starting at age 18 y or 5-10 y before the earliest known thyroid cancer in the family, whichever is earlier
- Colonoscopy, starting at age 35 y, then every 5 y or more frequently if patient is symptomatic or polyps found
- Consider renal ultrasound starting at age 40 y, then every 1-2 y
- Dermatological management may be indicated for some patients
- Consider psychomotor assessment in children at diagnosis and brain MRI if there are symptoms
- · Education regarding the signs and symptoms of cancer

Adapted with permission from the NCCN Clinical Practice Guidelines in Oncology (NCCN Guidelines(r)) for Genetic/Familial High-Risk Assessment: Breast and Ovarian V.1.2014. (c) 2014 National Comprehensive Cancer Network, Inc. All rights reserved. The NCCN Guidelines(r) and illustrations herein may not be reproduced in any form for any purpose without the express written permission of the NCCN. To view the most recent and complete version of the NCCN Guidelines, go online to NCCN.org. NATIONAL COMPREHENSIVE CANCER NETWORK(r), NCCN(r), NCCN GUIDELINES(r), and all other NCCN Content are trademarks owned by the National Comprehensive Cancer Network, Inc.

BRRS is characterized by macrocephaly (as in CS), lipomatosis and pigmented macules of the glans penis. Other features are high birth weight, hamartomatous intestinal polyposis and intellectual disability [23]. Multiple juvenile polyps have been reported in about 25% of cases [31]. Screening recommendations have not been established for BRRS but BRRS patients with *PTEN*-mutations should undergo the same surveillance programs as patients with CS.

PTEN-related Proteus syndrome and Proteus-like-syndrome

PTEN-related Proteus syndrome (PS) and Proteus-like syndrome are traditionally placed under the *PTEN*-hamartoma syndrome. The syndromes are characterized by disproportionate overgrowth of affected tissues and may affect the skeleton, skin and central nervous system. The clinical presentations of the syndromes vary greatly.

Lindhurst et al. found that PS is caused by a somatic activation mutation in AKT1 [32]. Although cases of patients with PS or Proteus-like-syndrome with PTENgermline mutation have been described [33,34] some has questioned the clinical diagnosis of these patients [35,36]. Nevertheless, both ATK1 and PTEN work in the PI3KCA/AKT - pathway. Treatment and surveillance of PS is based on experience from reported cases and is symptomatic, but the complications and symptoms of PS are often severe. Turner et al. [36] suggested periodic ophthalmologic evaluations and that baseline-brain MRI (because of CNS-complications) and educational intervention (because of cognitive impairment) could be considered. The association between deep vein thrombosis and PS has been reported several times and Turner et al. [36] concluded that pulmonary embolism is a major contributor to early mortality in PS. However, there is still no evidence or data to support recommendation of anticoagulation therapy.

Peutz-Jeghers syndrome

Peutz-Jeghers syndrome (PJS) is characterized by mucocutanous melanosis, polyposis of the GI-tract, luminal gastrointestinal cancer and extraintestinal cancer. The incidence has been estimated to be approximately 1:8300 and 1:200.000 [37]. About 55% of patients have an affected parent.

Patients often present themselves in infancy or early childhood with rectal bleeding, intestinal invagination, anemia and mucocutaneous pigmentations. The latter are present in approximately 95% of patients and occur on the lips, buccal mucosa and the perianal area. The lesions might fade after puberty but may persist on the

buccal mucosa [8]. The number of polyps might vary from one to hundreds and are located throughout the GI-tract although mostly in the small intestines and colon [8] (Figure 3). The polyps reveal a characteristic histopathology as described earlier: The polyps have convoluted, elongated glands and an arborizing pattern of growth and consist of a branching framework of smooth muscle and connective tissue lined by normal epithelium [38]. The polyps may also be found extra-intestinally e.g. in the gall bladder, the bronchi, the urinary bladder and the ureter [39].

PJS is inherited in an autosomal dominant manner. Germline mutations can be found in *STK11* and include point-mutations as well as larger deletions. *STK11* is a tumour suppressor gene affecting the mTOR pathway. Mutations can be found in up to 94% of patients who fulfil the diagnostic criteria [40].

Diagnosis is based on the clinical presentation, the characteristic histopathology of the polyps, the results of genetic testing and family history. The diagnosis can be made when one of the following criteria is present:

- 1. Two or more histologically confirmed Peutz-Jeghers polyps
- 2. Any number of PJ-polyps detected in one individual who has a family history of PJS within close relative(s).
- 3. Characteristic mucocutaneous pigmentation in an individual who has a family history of PJS within close relative(s).
- 4. Any number of PJ-polyps in an individual who also has characteristic mucocutaneous pigmentations.

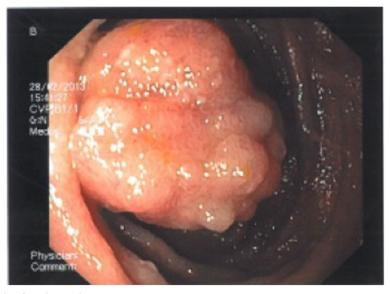

Figure 3 Peutz-Jeghers polyp found at endoscopy.

Table 4 Relative risk of cancer in Peutz-Jeghers syndrome

	Resta et al. [41]	Giardiello et al. [42]		
Study design	Retrospective cohort study	Meta-analysis		
Any cancer	15.1 (CI 10.5-21.2)	15.2		
Breast	12.5 (CI 5.1-26.0)	15.2		
Cervix	55.6 (CI 17.7-134.0)	1.5		
Gynaecological cancers	27.7 (CI 11.3-57.6)	NA		
Colorectal cancer	13.5 (CI 4.3-32-5)	84.0 (Colon)		
Pancreas	139.7 (CI 61.1-276.4)	132		
Gastrointestinal cancer	126.2 (CI 73.3-203.4)	NA		
Ovary	NA	27.0		
Uterus	NA	16.0		
Testes	NA	4.5		
Lung	NA	17.0		
Small intestines	NA	520.0		
Stomach	NA	213.0		
Oesophagus	NA	57.0		

The increased risk of cancer in the GI-tract as well as extra-intestinal cancer in patients with PJS is well documented and high (Table 4). Resta et al. investigated the prevalence and risk of cancer in a retrospective cohort study of 119 patients who either fulfilled the diagnostic criteria or had a mutation in STK11 [41]. The most frequent sites of malignancy were the GI-tract and the breast. Giardiello et al. conducted a meta-analysis of 210 individuals described in six publications. A statistically high significant RR for both GI-cancer and extra intestinal cancer was observed, but no significant RR for testicular or cervical cancer [42] (Table 4); the overall cumulative risk for cancer was over 90% in patients with PJS. Van Lier et al. concluded that PJS patients already at a young age carry a high cancer risk and the authors found the average age at cancer-diagnosis (not sitespecific) to be 42 years [43]. The cumulative risk of cancer increases with age in several studies [41,44].

Surveillance is essential because of the risk of complications to polyps such as intussusception as well as the increased risk of cancer. Especially surveillance of the breast, colon and rectum and the small intestines should be established. Different guidelines and recommendations have been suggested through the past decade [8,37,38,45], however, Beggs et al. [8] compared the surveillance programs described in the literature. The authors advocate to postpone the endoscopic screening of the GI-tract until late childhood/early adolescence and suggest that a baseline colonoscopy and upper gastroscopy is performed at age 8 years, or earlier if the patient is symptomatic, and repeated every third year if polyps are detected [8]. Otherwise the screening program should begin at age 18 and then performed every 3 years. At the age of 50 years the frequency of screening is suggested to increase to every 1-2 years because of the age-depending cancer risk. Beggs et al. suggested that small bowel screening should be initiated at age 8 and performed every 3 years if polyps were found or else from age 18. Korsse et al. discussed radiologic and endoscopic imaging modalities of the small bowel and suggested small bowel surveillance in PJS patients every 2-3 years from age 8-10 (40). Korsse et al. also stated that the removal of small bowel hamartomas reduces the need for elective and emergency laparotomy and that when significant polyps are detected (10-15 mm) push enteroscopy should be the preferred and polyps removed [46].

Routine-screening of pancreas has recently been investigated and the authors found that surveillance should only be performed in defined research protocols as surveillance has not yet proven to reduce mortality [47].

As part of the Dutch recommendations for surveillance *Van lier et al.* suggested that patients with a positive family history were screened with physical examination including testicular palpation and haemoglobin analysis from the age of 10 years [43]. Breast examination and breast MRI should start from 25 years of age. Colonoscopy should start at age 25–30 years with an interval of 2–5 years depending on findings (38).

Hereditary mixed polyposis syndrome

Hereditary mixed polyposis syndrome (HMPS) was described by Whitelaw et al. in a large family with atypical

Table 5 List of other syndromes where hamartomatous polyps are frequent

	Clinical hallmarks	Gene	Cancer
Gorlin syndrome	Keratocysts of the jaw, hyperkeratosis of palm and soles, basal cell carcinomas, skeleton abnormalities, macrocephaly, frontal bossing	PTCH1	Basal cell carcinomas, medullablastoma
Multiple endocrine neoplasia type 2B	Mucosal neuromas of the lips an tongue, medullated corneal nerve fibers, distinctive facies with enlarged lips and tongue, an asthenic "marfarnoid habitus, and medullary thyroid cancer.	RET	Medullary thyroid cancer, pheochromocytoma
Neurofibromatosis type 1	Café au lait spots, axillary and inguinal freckling, and neurofibromas.	NF1	Optic gliomas, malignant peripherical nerve sheath tumours, breast
Birt-Hogg-Dubé	Skin fibrofolliculomas, spontaneous pneumothorax	FLCN	Renal

polyps and an autosomal dominant pattern of inheritance [48]. The condition is characterized by an atypical pattern of polyposis in the colon and rectum. Affected individuals may develop juvenile polyps, hyperplastic polyps or adenomas. Colorectal carcinoma occurs in a high proportion of reported families [49]. The genetic cause (s) of HMPS remains elusive. HMPS has been mapped to the chromosomal region of 10q23, which includes *BMPR1A* [50] and O'Riordan et al. found a *BMPR1A* mutation in one family [51]. Jaeger et al. reported that a duplication in the 3' end of the SCG5 gene and a region upstream of GREM1-locus can cause HMPS [49].

Consensus surveillance programs have not been published and the existing literature is not sufficient to recommend or suggest frequency of surveillance. However, as *BMPR1A* mutation-carriers have a high risk of cancer in JPS, it seems reasonable to offer mutations-carriers a surveillance program with colonoscopy [51].

Other syndromes with the presence of hamartomatous polyps

The presence of hamartomatous polyps is described in patients with other syndromes such as Neurofibromatosis type 1, Multiple Endocrine Neoplasia type 2B, Gorlin Syndrome and Birt-Hogg-Dubé. The syndromes are listed in Table 5.

Cronkhite-Canada Syndrome is also characterized by gastrointestinal hamartomatous polyposis and is sometimes classified as a HPS. The syndrome is not considered to be hereditary but appears to be an autoimmune inflammatory condition [52].

Genetic testing

The sometimes-difficult clinical and histopathological distinction between different HPS makes genetic testing important in the diagnostic approach to these patients. The development of *Next Generation Sequencing (NGS)* makes it possible to sequence DNA in a faster and less expensive way compared to traditional Sanger-sequencing. NGS holds a lot of possibilities for patients suspected of a polyposis syndrome, as it is now possible the test a panel of genes – or even all genes (exome-sequencing) -making an early and precise diagnosis. Nevertheless, it is not always possible – despite a clear histological and endoscopic diagnosis as well as a positive family history- to detect a germline mutation in any of the known genes. This indicates that new candidate genes are still to be discovered and that the genetic technology could be improved.

Conclusion

Hamartomatous Polyposis Syndromes (HPS) are rare genetic syndromes characterized by the development of hamartomatous polyps in the gastrointestinal tract and an increased risk of cancer. Early diagnosis is important as affected patients and at-risk family members should be offered surveillance from an early age. The rapid development in genetics makes it possible to use genetic testing more often and thus genetic counselling should be a cornerstone in families with Hamartomatous Polyposis Syndromes.

Abbreviations

GI-tract: Gastrointestinal tract; HPS: Hamartomatous Polyposis Syndromes; NGS: Next Generation Sequencing; JPS: Juvenile polyposis syndrome; PJS: Peutz-Jeghers syndrome; CS: Cowden Syndrome; BRRS: Bannayan-Riley-Ruvalcaba Syndrome; PS: Proteus syndrome; MEN2B: Multiple Endocrine Neoplasia type 2B; SIR: Standardised incidence ratio.

Competing interests

The authors declare that they have no competing interests.

Authors' contributions

JAM: The main author who has conducted the main part of the literature search and written the first draft. QN: Contributed especially to the sections concerning surveillance and surgical interventions. BK: Contributed mainly to the sections concerning genetics and Next Generation Sequencing. NCB: Contributed especially to the section of Peutz-Jeghers Syndrome as well as providing pictures for the review. HTP: Contributed with histopathological descriptions and illustrations. OLB: Contributed especially to the part of Juvenile Polyposis syndrome, genetics and surveillance. All authors read and approved the final manuscript.

Author details

¹Department of Clinical Genetics, Odense University Hospital and Institute of Clinical Research, University of Southern Denmark, Sdr. Boulevard 29, 5000 Odense C, Denmark. ²Surgical Department A, Odense University Hospital Denmark, Sdr. Boulevard 29, 5000 Odense C, Denmark. ³Department of Clinical Genetics, Odense University Hospital Denmark, Sdr. Boulevard 29, 5000 Odense C, Denmark. ⁴Department of Surgery, Hvidovre Hospital, Kettegaard Alle 30, 2650 Hvidovre, Denmark. ⁵Department of Pathology, Odense University Hospital, Sdr. Boulevard 29, 5000 Odense C, Denmark.

Received: 8 April 2014 Accepted: 19 June 2014 Published: 15 July 2014

References

- Hoffenberg EJ, Sauaia A, Maltzman T, Knoll K, Ahnen DJ: Symptomatic colonic polyps in childhood: not so benign. J Pediatr Gastroenterol Nutr 1999, 28:175–181.
- Brosens LA, Langeveld D, van Hattem WA, Giardiello FM, Offerhaus GJ: Juvenile polyposis syndrome. World J Gastroenterol 2011, 17:4839–4844.
- Latchford AR, Neale K, Phillips RK, Clark SK: Juvenile polyposis syndrome: a study of genotype, phenotype, and long-term outcome. Dis Colon Rectum 2012. 55:1038–1043.
- Jass JR: Colorectal polyposes: from phenotype to diagnosis. Pathol Res Pract 2008, 204:431–447.
- Nugent KP, Talbot IC, Hodgson SV, Phillips RK: Solitary juvenile polyps: not a marker for subsequent malignancy. Gastroenterology 1993, 105:698–700.
- Uppal S, Mistry D, Coatesworth AP: Cowden disease: a review. Int J Clin Pract 2007, 61:645–652.
- 7. Marsh DJ, Coulon V, Lunetta KL, Rocca-Serra P, Dahia PL, Zheng Z, Liaw D, Caron S, Duboue B, Lin AY, Richardson AL, Bonnetblanc JM, Bressieux JM, Cabarrot-Moreau A, Chompret A, Demange L, Eeles RA, Yahanda AM, Fearon ER, Fricker JP, Gorlin RJ, Hodgson SV, Huson S, Lacombe D, LePrat F, Odent S, Toulouse C, Olopade OI, Sobol H, Tishler S, et al: Mutation spectrum and genotype-phenotype analyses in Cowden disease and Bannayan-Zonana syndrome, two hamartoma syndromes with germline PTEN mutation. Hum Mol Genet 1998, 7:507–515.
- Beggs AD, Latchford AR, Vasen HF, Moslein G, Alonso A, Aretz S, Bertario L, Blanco I, Bulow S, Burn J, Capella G, Colas C, Friedl W, Møller P, Hes FJ, Järvinen H, Mecklin JP, Nagengast FM, Parc Y, Philips RK, Hyer W, de Leon Ponz M, Renkonen-Sinisalo L, Sampson JR, Stormorken A, Tejpar S, Thomas HJ, Wijnen JT, Clark SK, Hodgson SV, et al: Peutz-Jeghers

- syndrome: a systematic review and recommendations for management. *Gut* 2010, **59**:975–986.
- Manfredi M: Hereditary hamartomatous polyposis syndromes: understanding the disease risks as children reach adulthood. Gastroenterol Hepatol (N Y) 2010, 6:185–196.
- Jass JR, Williams CB, Bussey HJ, Morson BC: Juvenile polyposis-a precancerous condition. Histopathology 1988, 13:619–630.
- 11. Howe JR, Mitros FA, Summers RW: The risk of gastrointestinal carcinoma in familial juvenile polyposis. *Ann Surg Oncol* 1998, **5**:751–756.
- Brosens LA, van Hattem A, Hylind LM, Iacobuzio-Donahue C, Romans KE, Axilbund J, Cruz-Correa M, Tersmette AC, Offerhaus GJ, Giardiello FM: Risk of colorectal cancer in juvenile polyposis. Gut 2007, 56:965–967.
- 13. Walpole IR, Cullity G: Juvenile polyposis: a case with early presentation and death attributable to adenocarcinoma of the pancreas. *Am J Med Genet* 1989, **32**:1–8.
- Aretz S, Stienen D, Uhlhaas S, Stolte M, Entius MM, Loff S, Back W, Kaufmann A, Keller KM, Blaas SH, Siebert R, Vogt S, Spranger S, Holinski-Feder E, Sunde L, Propping P, Friedl W: High proportion of large genomic deletions and a genotype phenotype update in 80 unrelated families with juvenile polyposis syndrome. J Med Genet 2007, 44:702–709.
- Friedl W, Uhlhaas S, Schulmann K, Stolte M, Loff S, Back W, Mangold E, Stern M, Knaebel HP, Sutter C, Weber RG, Pistorius S, Burger B, Propping P: Juvenile polyposis: massive gastric polyposis is more common in MADH4 mutation carriers than in BMPR1A mutation carriers. Hum Genet 2002, 111:108–111.
- Oncel M, Church JM, Remzi FH, Fazio VW: Colonic surgery in patients with juvenile polyposis syndrome: a case series. Dis Colon Rectum 2005, 48:49–55. discussion 55–46.
- Howe JR, Ringold JC, Hughes JH, Summers RW: Direct genetic testing for Smad4 mutations in patients at risk for juvenile polyposis. Surgery 1999, 126:162–170.
- Cairns SR, Scholefield JH, Steele RJ, Dunlop MG, Thomas HJ, Evans GD, Eaden JA, Rutter MD, Atkin WP, Saunders BP, Lucassen A, Jenkins P, Fairclough PD, Woodhouse CR: Guidelines for colorectal cancer screening and surveillance in moderate and high risk groups (update from 2002). Gut 2010, 59:666–689.
- McDonald J, Bayrak-Toydemir P, Pyeritz RE: Hereditary hemorrhagic telangiectasia: an overview of diagnosis, management, and pathogenesis. Genet Med 2011, 13:607–616.
- Teekakirikul P, Milewicz DM, Miller DT, Lacro RV, Regalado ES, Rosales AM, Ryan DP, Toler TL, Lin AE: Thoracic aortic disease in two patients with juvenile polyposis syndrome and SMAD4 mutations. Am J Med Genet A 2013, 161A:185–191.
- Dahdaleh FS, Carr JC, Calva D, Howe JR: Juvenile polyposis and other intestinal polyposis syndromes with microdeletions of chromosome 10q22-23. Clin Genet 2012, 81:110–116.
- Pilarski R, Burt R, Kohlman W, Pho L, Shannon KM, Swisher E: Cowden Syndrome and the PTEN Hamartoma Tumor Syndrome: Systematic Review and Revised Diagnostic Criteria. J Natl Cancer Inst 2013, 105:1607–1616.
- Pilarski R, Stephens JA, Noss R, Fisher JL, Prior TW: Predicting PTEN mutations: an evaluation of Cowden syndrome and Bannayan-Riley-Ruvalcaba syndrome clinical features. J Med Genet 2011, 48:505–512.
- 24. Eng C: Will the real Cowden syndrome please stand up: revised diagnostic criteria. *J Med Genet* 2000, **37**:828–830.
- Bubien V, Bonnet F, Brouste V, Hoppe S, Barouk-Simonet E, David A, Edery P, Bottani A, Layet V, Caron O, Gilbert-Dussardier B, Delnatte C, Dugast C, Fricker JP, Bonneau D, Sevenet N, Longy M, Caux F: High cumulative risks of cancer in patients with PTEN hamartoma tumour syndrome. J Med Genet 2013, 50:255–263.
- Tan MH, Mester JL, Ngeow J, Rybicki LA, Orloff MS, Eng C: Lifetime cancer risks in individuals with germline PTEN mutations. Clin Cancer Res 2012, 18:400–407.
- 27. Coriat R, Mozer M, Caux F, Chryssostalis A, Terris B, Grandjouan S, Benamouzig R, Martin A, Chaussade S: Endoscopic findings in Cowden syndrome. *Endoscopy* 2011, **43**:723–726.
- Heald B, Mester J, Rybicki L, Orloff MS, Burke CA, Eng C: Frequent gastrointestinal polyps and colorectal adenocarcinomas in a prospective series of PTEN mutation carriers. Gastroenterology 2010, 139:1927–1933.
- Stanich PP, Owens VL, Sweetser S, Khambatta S, Smyrk TC, Richardson RL, Goetz MP, Patnaik MM: Colonic polyposis and neoplasia in Cowden syndrome. Mayo Clin Proc 2011, 86:489–492.

- 30. Referenced with permission from the NCCN Clinical Practice Guidelines in Oncology (NCCN Guidelines(r)) for Genetic/Familial High-Risk Assessment: Breast and Ovarian V.1.2014. (c) National Comprehensive Cancer Network, Inc 2014. All rights reserved. Accessed [June 28, 2014]. To view the most recent and complete version of the guideline, go online to www.nccn.org. NATIONAL COMPREHENSIVE CANCER NETWORK(r), NCCN(r), NCCN GUIDELINES(r), and all other NCCN Content are trademarks owned by the National Comprehensive Cancer Network, Inc.
- 31. Gorlin RJ, Cohen MM Jr, Condon LM, Burke BA: Bannayan-Riley-Ruvalcaba syndrome. *Am J Med Genet* 1992, **44**:307–314.
- 32. Lindhurst MJ, Sapp JC, Teer JK, Johnston JJ, Finn EM, Peters K, Turner J, Cannons JL, Bick D, Blakemore L, Blumhorst C, Brockmann K, Calder P, Cherman N, Deardorff MA, Everman DB, Golas G, Greenstein RM, Kato BM, Keppler-Noreuil KM, Kuznetsov SA, Miaymoto RT, Newman K, Ng D, O'Brien K, Rothenberg S, Schwartzentruber DJ, Singhai V, Trabosco R, Upton J, et al: A mosaic activating mutation in AKT1 associated with the Proteus syndrome. N Enal J Med 2011, 365:611–619.
- Smith JM, Kirk EP, Theodosopoulos G, Marshall GM, Walker J, Rogers M, Field M, Brereton JJ, Marsh DJ: Germline mutation of the tumour suppressor PTEN in Proteus syndrome. J Med Genet 2002, 39:937–940.
- Zhou X, Hampel H, Thiele H, Gorlin RJ, Hennekam RC, Parisi M, Winter RM, Eng C: Association of germline mutation in the PTEN tumour suppressor gene and Proteus and Proteus-like syndromes. *Lancet* 2001, 358:210–211.
- 35. Cohen MM Jr, Turner JT, Biesecker LG: Proteus syndrome: misdiagnosis with PTEN mutations. *Am J Med Genet A* 2003, **122A**:323–324.
- Turner JT, Cohen MM Jr, Biesecker LG: Reassessment of the Proteus syndrome literature: application of diagnostic criteria to published cases. Am J Med Genet A 2004, 130A:111–122.
- van Lier MG, Wagner A, Mathus-Vliegen EM, Kuipers EJ, Steyerberg EW, van Leerdam ME: High cancer risk in Peutz-Jeghers syndrome: a systematic review and surveillance recommendations. Am J Gastroenterol 2010, 105:1258–1264. author reply 1265.
- Giardiello FM, Trimbath JD: Peutz-Jeghers syndrome and management recommendations. Clin Gastroenterol Hepatol 2006, 4:408

 –415.
- Vogel T, Schumacher V, Saleh A, Trojan J, Moslein G: Extraintestinal polyps in Peutz-Jeghers syndrome: presentation of four cases and review of the literature. Deutsche Peutz-Jeghers-Studiengruppe. Int J Colorectal Dis 2000, 15:118–123.
- Aretz S, Stienen D, Uhlhaas S, Loff S, Back W, Pagenstecher C, McLeod DR, Graham GE, Mangold E, Santer R, Propping P, Friedl W: High proportion of large genomic STK11 deletions in Peutz-Jeghers syndrome. Hum Mutat 2005, 26:513–519.
- 41. Resta N, Pierannunzio D, Lenato GM, Stella A, Capocaccia R, Bagnulo R, Lastella P, Susca FC, Bozzao C, Loconte DC, Sabbà C, Urso E, Sala P, Fornasarig M, Grammatico P, Piepoli A, Host C, Turchetti D, Viel A, Memo L, Giunti L, Stigliano V, Varesco L, Bertario L, Genuardi M, Lucci Cordisco E, Tibletti MG, Di Gregorio C, Andriulli A, de Leon Ponz M, et al: Cancer risk associated with STK11/LKB1 germline mutations in Peutz-Jeghers syndrome patients: results of an Italian multicenter study. Dig Liver Dis 2013, 45:606–611.
- Giardiello FM, Brensinger JD, Tersmette AC, Goodman SN, Petersen GM, Booker SV, Cruz-Correa M, Offerhaus JA: Very high risk of cancer in familial Peutz-Jeghers syndrome. Gastroenterology 2000, 119:1447–1453.
- van Lier MG, Westerman AM, Wagner A, Looman CW, Wilson JH, de Rooij FW, Lemmens VE, Kuipers EJ, Mathus-Vliegen EM, van Leerdam ME: High cancer risk and increased mortality in patients with Peutz-Jeghers syndrome. Gut 2011, 60:141–147.
- 44. Hearle N, Schumacher V, Menko FH, Olschwang S, Boardman LA, Gille JJ, Keller JJ, Westerman AM, Scott RJ, Lim W, Trimbath JD, Giardiello FM, Gruber SB, Offerhaus GJ, de Rooij FW, Wilson JH, Hansmann A, Möslein G, Royer-Pokora B, Vogel T, Phillips RK, Spigelman AD, Houlston RS: Frequency and spectrum of cancers in the Peutz-Jeghers syndrome. Clin Cancer Res 2006. 12:3209–3215.
- Barnard J: Screening and surveillance recommendations for pediatric gastrointestinal polyposis syndromes. J Pediatr Gastroenterol Nutr 2009, 48(Suppl 2):S75–S78.
- 46. Korsse SE, Dewint P, Kuipers EJ, van Leerdam ME: Small bowel endoscopy and Peutz-Jeghers syndrome. Best Pract Res Clin Gastroenterol 2012, 26:263–278.
- 47. Korsse SEHF, van Lier MG, Biermann K, Offerhaus GJ, Krak N, Looman CW, van Veelen W, Kuipers EJ, Wagner A, Dekker E, Mathus-Vliegen EM,

- Fockens P, van Leerdam ME, Bruno MJ: Pancreatic cancer risk in Peutz-Jeghers syndrome patients: a large cohort study and implications for surveillance. *J Med Genet* 2013, **50**:59–64.
- Whitelaw SC, Murday VA, Tomlinson IP, Thomas HJ, Cottrell S, Ginsberg A, Bukofzer S, Hodgson SV, Skudowitz RB, Jass JR, Talbot IC, Northover JM, Bodmer WF, Solomon E: Clinical and molecular features of the hereditary mixed polyposis syndrome. *Gastroenterology* 1997, 112:327–334.
- Jaeger E, Leedham S, Lewis A, Segditsas S, Becker M, Cuadrado PR, Davis H, Kaur K, Heinimann K, Howarth K, East J, Taylor J, Thomas H, Tomlinson I: Hereditary mixed polyposis syndrome is caused by a 40-kb upstream duplication that leads to increased and ectopic expression of the BMP antagonist GREM1. Nat Genet 2012, 44:699–703.
- Cao X, Eu KW, Kumarasinghe MP, Li HH, Loi C, Cheah PY: Mapping of hereditary mixed polyposis syndrome (HMPS) to chromosome 10q23 by genomewide high-density single nucleotide polymorphism (SNP) scan and identification of BMPR1A loss of function. J Med Genet 2006, 43:e13.
- O'Riordan JM, O'Donoghue D, Green A, Keegan D, Hawkes LA, Payne SJ, Sheahan K, Winter DC: Hereditary mixed polyposis syndrome due to a BMPR1A mutation. Colorectal Dis 2010, 12:570–573.
- Sweetser S, Ahlquist DA, Osborn NK, Sanderson SO, Smyrk TC, Chari ST, Boardman LA: Clinicopathologic features and treatment outcomes in Cronkhite-Canada syndrome: support for autoimmunity. *Dig Dis Sci* 2012, 57:496–502.

doi:10.1186/1750-1172-9-101

Cite this article as: Jelsig et al.: Hamartomatous polyposis syndromes: A review. Orphanet Journal of Rare Diseases 2014 9:101.

Submit your next manuscript to BioMed Central and take full advantage of:

- Convenient online submission
- Thorough peer review
- No space constraints or color figure charges
- Immediate publication on acceptance
- Inclusion in PubMed, CAS, Scopus and Google Scholar
- Research which is freely available for redistribution

Submit your manuscript at www.biomedcentral.com/submit

